Annals of Clinical Microbiology and Antimicrobials

Case report

Fatal necrotizing pneumonia due to a Panton-Valentine leukocidin positive community-associated methicillin-sensitive *Staphylococcus aureus* and Influenza co-infection: a case report

Jill C Roberts^{*1}, Sam P Gulino², K Kealy Peak¹, Vicki A Luna¹ and Roger Sanderson³

Address: ¹Center for Biological Defense, College of Public Health, University of South Florida, Tampa Florida, USA, ²College of Medicine, University of South Florida and Hillsborough County Medical Examiner Department, Tampa Florida, USA and ³Bureau of Laboratories – Tampa, Florida Department of Health, Tampa, Florida, USA

Email: Jill C Roberts* - jroberts@health.usf.edu; Sam P Gulino - gulinos@hillsboroughcounty.org; K Kealy Peak - kpeak1@health.usf.edu; Vicki A Luna - vluna@health.usf.edu; Roger Sanderson - Roger_Sanderson@doh.state.fl.us

* Corresponding author

Published: 19 February 2008

Annals of Clinical Microbiology and Antimicrobials 2008, 7:5 doi:10.1186/1476-0711-7-5

This article is available from: http://www.ann-clinmicrob.com/content/7/1/5

© 2008 Roberts et al; licensee BioMed Central Ltd.

This is an Open Access article distributed under the terms of the Creative Commons Attribution License (<u>http://creativecommons.org/licenses/by/2.0</u>), which permits unrestricted use, distribution, and reproduction in any medium, provided the original work is properly cited.

Abstract

Recent studies have described a number of fatalities due to methicillin-resistant *Staphylococcus aureus* (MRSA) and influenza virus co-infection. MRSA isolates provide a challenge to caregivers due to inherent wide range antibiotic resistance. Many facilities have instituted screening methods, based on the presence of antibiotic resistance genes, to identify MRSA positive patients upon admission. However, the resistance profile of the pathogen does not necessarily determine the severity of disease caused by that organism.

We describe a fatal case of necrotizing pneumonia in a patient co-infected with Influenza B and a community-associated, PVL-positive methicillin-susceptible *Staphylococcus aureus* (MSSA).

Background

Necrotizing pneumonia due to community-associated methicillin-resistant *Staphylococcus aureus* (CA-MRSA) is increasingly reported in otherwise healthy individuals [1]. Several cases of community-associated pneumonia (CAP) have been attributed to methicillin-resistant strains such as the USA 300 epidemic CA-MRSA clone and are often associated with influenza virus infection or influenza-like illness (ILI) [2]. The USA 300 clone harbors the gene encoding Panton-Valentine leukocidin (PVL) [3], a poreforming toxin that targets cells of the immune system [4]. Although the majority of CA-MRSA infections involving skin and soft tissue likely occur independent of PVL toxin production [5], PVL is required for lung tissue necrosis and inflammation as present in the rare, but frequently

fatal, cases of necrotizing pneumonia[4,6]. We report here a fatal case of necrotizing pneumonia in a patient coinfected with Influenza B and a PVL-positive *Staphylococcus aureus* that in contrast to recent reported cases is methicillin-susceptible.

Case presentation

A previously healthy 30 year old black woman went to her local emergency department on April 12, 2007 with a 4 to 5 day history of sore throat, chills, fever and shortness of breath. A chest radiograph was performed and read as clear, however detail was obscured by abundant overlying soft tissue. She was diagnosed with bronchitis and treated with intravenous antibiotics and steroids. She was discharged to home with a prescription for albuterol and azi-

Open Access

Received: 3 December 2007 Accepted: 19 February 2008

thromycin, however the antibiotic was not utilized. Early the following morning, she developed worsening symptoms including hemoptysis. She was brought to the emergency room by ambulance. Vital signs at time of admission included a fever of 100.5°F (38°C), pulse of 165 bpm, and blood pressure of 104/53 mm Hg. In the emergency room, she developed hypotension and respiratory failure requiring intubation. A chest x-ray revealed bilateral pulmonary infiltrates and a right pleural effusion. She had a pronounced leukopenia (0.9/mm³) with 53% neutrophils. She was admitted to the intensive care unit with a diagnosis of septic shock with hemorrhagic pneumonia, and was treated with ceftriaxone and moxifloxacin. Additional antibiotics included gentamycin, ciprofloxacin, piperacillin, and tazobactam. The platelet count was initially normal but dropped quickly after admission. Despite aggressive care, including vasopressors and additional antibiotics, she died that night. A blood culture collected prior to death was positive for Staphylococcus aureus. The culture was resistant to amoxicillin, clarithromycin, erythromycin, and penicillin, and susceptible to the rest of the panel including oxacillin. The Florida Department of Health was notified of the death, as was the Hillsborough County Medical Examiner. An autopsy was performed the following day which revealed bilateral necrotizing bronchopneumonia with abscess formation and diffuse alveolar damage. Clusters of cocci were seen in alveoli along with macrophages. Focally, there was necrosis of blood vessel walls, associated with intra-alveolar hemorrhage. Larger bronchi revealed acute mucosal inflammation and epithelial necrosis. Acute tubular necrosis of the kidneys was also noted.

Methods and results

Specimens from blood, right and left lung were sent to the Florida Department of Health laboratory in Tampa. Viral studies were positive for influenza B using an RT-PCR protocol provided by the Centers for Disease Control and Prevention (Lindstrom, personal communication). Assay specifications are available from CDC upon request. S. aureus was cultured from blood and in tissue from both lungs. Molecular genotyping of the S. aureus isolate was performed using pulsed-field gel electrophoresis (PFGE) and multi-locus variable number tandem repeat fingerprinting (MLVF) as previously described [7,8]. The resulting pulsotypes, which were identical for the three patient samples, were compared to USA 300 (Figure 1) and over 400 S. aureus isolates in our database (data not shown) and no match was identified. Comparison of the MLVF pattern with common CA-MRSA patterns also demonstrated no known match. The disease progression suggested that this patient died of co-infection with CA-MRSA and influenza. However, the lack of a matching PFGE pattern in our database which consists of more than 400 CA-MRSA isolates collected in Florida over the past 5

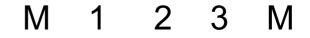

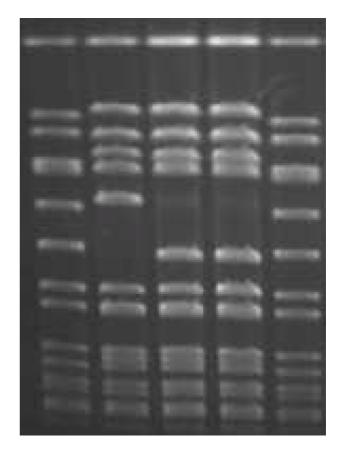

Figure I

Pulsed-field gel electrophoresis. Lanes are as follows; lane M: S. *aureus* standard *Smal* digested strain 8325, Lane 1: USA300 control strain, Lanes 2 and 3, patient blood and lung samples, respectively.

years [7] led us to suspect this isolate was not methicillinresistant. Disk diffusion susceptibility testing was performed as previously described [9] and the isolate proved to be susceptible to both oxacillin and cefoxitin. Penicillin-binding protein 2' detection was performed using a slide agglutination test (Denka Seiken Co, LTD., Tokyo, Japan), and PCR for the *mecA* gene was performed as previously described [10]. Results from these three tests demonstrated that the patient's isolate lacks both the protein product and the *mecA* gene. Microbroth dilution and Etest also confirmed the isolate is susceptible to oxacillin confirming its identity as a methicillin-susceptible *Staphylococcus aureus* (MSSA). PCR performed as previously described [11] demonstrated that the isolate was positive for the PVL toxin genes.

Conclusion

This case was the fourth case of fatal community associated *S. aureus* pneumonia co-infected with influenza B reported to the Florida Department of Health from January 1, 2007 through April 30, 2007. All four cases were reported from Hillsborough County Florida, 2007 estimated population 1,188,706. In contrast to the case presented herein, the three previous cases were confirmed MRSA and each was USA300 by PFGE. These cases age 4, 14 and 18 had similar presentations and clinical course to the MSSA case described here.

Fatal cases of community-acquired pneumonia due to coinfection with influenza and MRSA have increasingly been reported among previously healthy individuals [1]. In a recent morbidity and mortality weekly report, Jones-Nazar et al. [1] reported 10 cases of MRSA CAP with preceding or concurrent ILI in Louisiana and Georgia in which 60% of the patients succumbed to the illness. Severe CAP was also reported in nine states during the 2003-04 influenza season, 71% of cases with demonstrated influenza laboratory confirmation [2]. Previous studies have reported fatal cases of necrotizing pneumonia due to MSSA in patients with a history of influenzalike syndrome [12]. Studies of pneumonia caused by PVLpositive MRSA and MSSA have demonstrated a number of factors which predict mortality [12,13]. These factors included airway bleeding and leukopenia [12,13], both of which were reported clinical findings in the case described herein. In addition, the patient required mechanical ventilation following respiratory failure which has also been associated with fatal outcomes [13].

To our knowledge, our patient represents the first fatal case of community-acquired pneumonia in which co-incident infection with both influenza B and PVL-positive MSSA was laboratory confirmed.

Although MRSA is an uncommon cause of CAP, the Centers for Disease Control and Prevention has initiated active population-based surveillance for invasive MRSA disease in several locations in the United States [2]. A number of healthcare facilities have initiated methods to screen incoming patients for MRSA using nasal swabs and commercially available media such as MRSAID (bioMerieux), MRSA Select (Bio-Rad Laboratories), and CHROMagar MRSA (Becton Dickinson Microbiology) [14]. Detection of MRSA from nasal swabs can also be performed using molecular techniques such as IDI-MRSA (GeneOhm Sciences, Sheffield, UK), and other PCR-based techniques. However, selective media are inhibitory to MSSA and the organism does not possess the SCC mec target used for many of the PCR reactions. Therefore, colonization and/ or infection with MSSA may be missed upon screening.

This case report illustrates that *S. aureus* isolates containing highly virulent toxin genes, such as PVL, may be deadly in patients co-infected with influenza, regardless of the *S. aureus* antibiotic susceptibilities.

Competing interests

The author(s) declare that they have no competing interests.

Authors' contributions

JCR performed PFGE, MLVA, PVL PCR, and authored manuscript. SPG provided autopsy information and authored autopsy section of manuscript. KKP performed disk diffusion, PBP2a testing. VAL performed microbroth dilution. RS provided chart review and authored case history and country epidemiology section of manuscript. All authors read and approved the final manuscript.

Consent

This case report represents a fatal case of disease. The data presented herein was provided with all clinical identifiers removed as per HIPAA guidelines. As such, the identification of the patient is unknown to the authors.

References

- Jones-Nazar C Robertson, D., Eavey, J., Kravel, L., Brian, F., Mayeux, LJ., Trant, C.: Severe methicillin-resistant Staphylococcus aureus community-acquired pneumonia associated with influenza--Louisiana and Georgia, December 2006-January 2007. MMWR Morb Mortal Wkly Rep 2007, 56:325-329.
- Hageman JC, Uyeki TM, Francis JS, Jernigan DB, Wheeler JG, Bridges CB, Barenkamp SJ, Sievert DM, Srinivasan A, Doherty MC, McDougal LK, Killgore GE, Lopatin UA, Coffman R, MacDonald JK, McAllister SK, Fosheim GE, Patel JB, McDonald LC: Severe communityacquired pneumonia due to Staphylococcus aureus, 2003-04 influenza season. Emerg Infect Dis 2006, 12:894-899.
- Tenover FC, McDougal LK, Goering RV, Killgore G, Projan SJ, Patel JB, Dunman PM: Characterization of a strain of communityassociated methicillin-resistant Staphylococcus aureus widely disseminated in the United States. J Clin Microbiol 2006, 44:108-118.
- Kahl BC, Peters G: Microbiology. Mayhem in the lung. Science 2007, 315:1082-1083.
- Wang R, Braughton KR, Kretschmer D, Bach TH, Queck SY, Li M, Kennedy AD, Dorward DW, Klebanoff SJ, Peschel A, Deleo FR, Otto M: Identification of novel cytolytic peptides as key virulence determinants for community-associated MRSA. Nat Med 2007, 13(12):1510-1514. Epub 2007 Nov 11.
- Labandeira-Rey M, Couzon F, Boisset S, Brown EL, Bes M, Benito Y, Barbu EM, Vazquez V, Hook M, Etienne J, Vandenesch F, Bowden MG: Staphylococcus aureus Panton-Valentine leukocidin causes necrotizing pneumonia. Science 2007, 315:1130-1133.
- Roberts JC, Krueger RL, Peak KK, Veguilla W, Cannons AC, Amuso PT, Cattani J: Community-associated methicillin-resistant Staphylococcus aureus epidemic clone USA300 in isolates from Florida and Washington. J Clin Microbiol 2006, 44:225-226.
- Sabat A, Krzyszton-Russjan J, Strzalka W, Filipek R, Kosowska K, Hryniewicz W, Travis J, Potempa J: New method for typing Staphylococcus aureus strains: multiple-locus variable-number tandem repeat analysis of polymorphism and genetic relationships of clinical isolates. J Clin Microbiol 2003, 41:1801-1804.
 Skov R, Smyth R, Larsen AR, Bolmstrom A, Karlsson A, Mills K,
- Skov R, Smyth R, Larsen AR, Bolmstrom A, Karlsson A, Mills K, Frimodt-Moller N, Kahlmeter G: Phenotypic detection of methicillin resistance in Staphylococcus aureus by disk diffusion testing and Etest on Mueller-Hinton agar. J Clin Microbiol 2006, 44:4395-4399.

- Oliveira DC, de Lencastre H: Multiplex PCR strategy for rapid identification of structural types and variants of the mec element in methicillin-resistant Staphylococcus aureus. Antimicrob Agents Chemother 2002, 46:2155-2161.
- Lina G, Piemont Y, Godail-Gamot F, Bes M, Peter MO, Gauduchon V, Vandenesch F, Etienne J: Involvement of Panton-Valentine leukocidin-producing Staphylococcus aureus in primary skin infections and pneumonia. *Clin Infect Dis* 1999, 29:1128-1132.
- Gillet Y, Issartel B, Vanhems P, Fournet JC, Lina G, Bes M, Vandenesch F, Piemont Y, Brousse N, Floret D, Etienne J: Association between Staphylococcus aureus strains carrying gene for Panton-Valentine leukocidin and highly lethal necrotising pneumonia in young immunocompetent patients. *Lancet* 2002, 359:753-759.
- Gillet Y, Vanhems P, Lina G, Bes M, Vandenesch F, Floret D, Etienne J: Factors predicting mortality in necrotizing communityacquired pneumonia caused by Staphylococcus aureus containing Panton-Valentine leukocidin. Clin Infect Dis 2007, 45:315-321.
- 14. Rubinovitch B, Pittet D: Screening for methicillin-resistant Staphylococcus aureus in the endemic hospital: what have we learned? J Hosp Infect 2001, 47:9-18.

